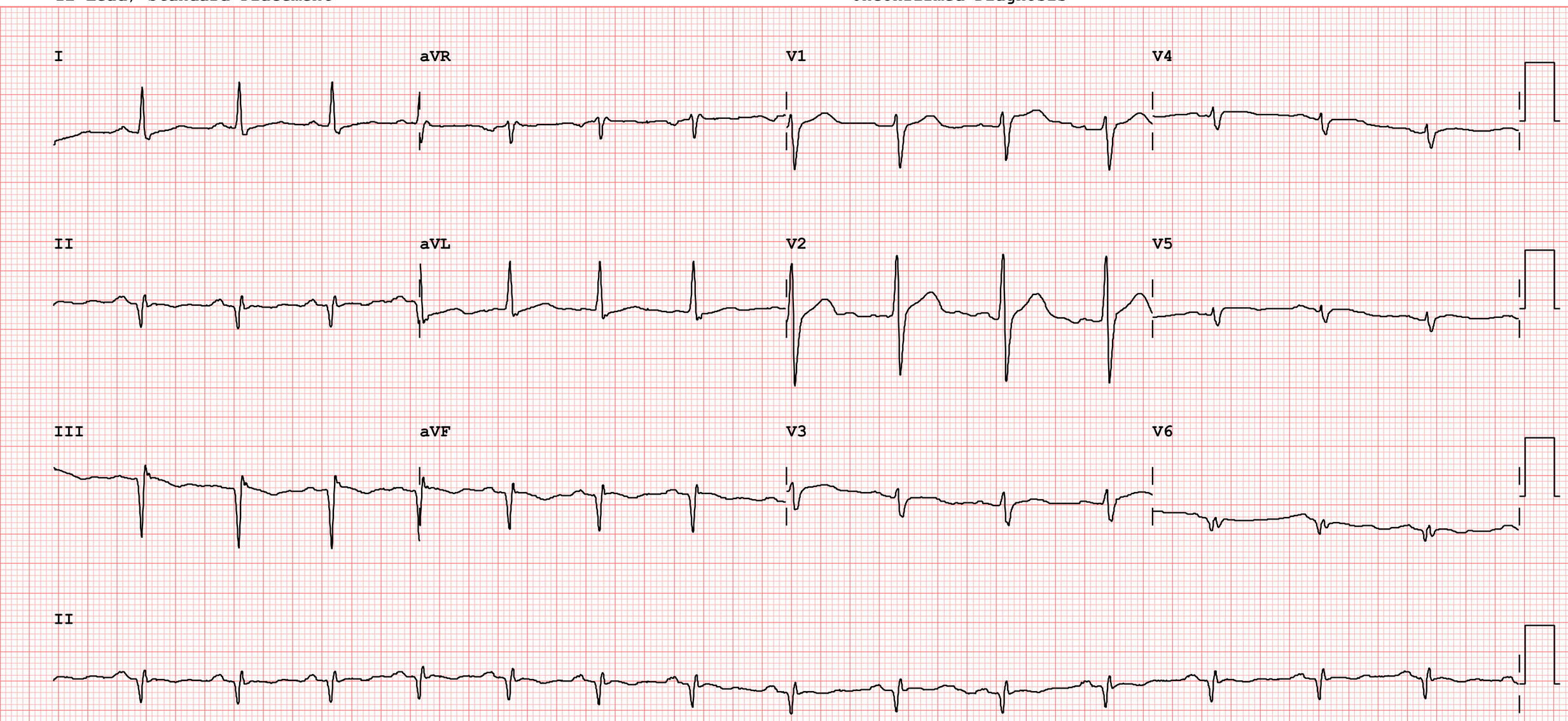
SYED AHMEDPASHA 03/06/2024 16:26:38

33 Years Male SRINIVASA HEART CENTRE,HNK,WGL.

Rate	89	. SINUS RHYTHM	normal P axis, V-rate 50- 99
RR	674	. BORDERLINE IVCD WITH LAD	QRSd >112mS, axis(-90,-30)
PR	154	. INFERIOR INFARCT, AGE INDETERMINATE	Q>35mS, T neg, II III aVF
QRSD	113	. ABNORMAL LATERAL Q WAVES	Q >35mS, V5 V6 I aVL
QT	363	. BORDERLINE ST ELEVATION, ANTERIOR LEADS	ST >0.15mV in V1-V4
QTcB	442	. BASELINE WANDER IN LEAD(S) V2,V3,V5,V6	
QTcF	414		
--AXIS--			
P	50		
QRS	-52		
T	-57		

- ABNORMAL ECG -

12 Lead; Standard Placement Unconfirmed Diagnosis



Device: Speed: 25 mm/sec Limb: 10 mm/mV Chest: 10.0 mm/mV F 60~ 0.15-150 Hz 100B CL P?